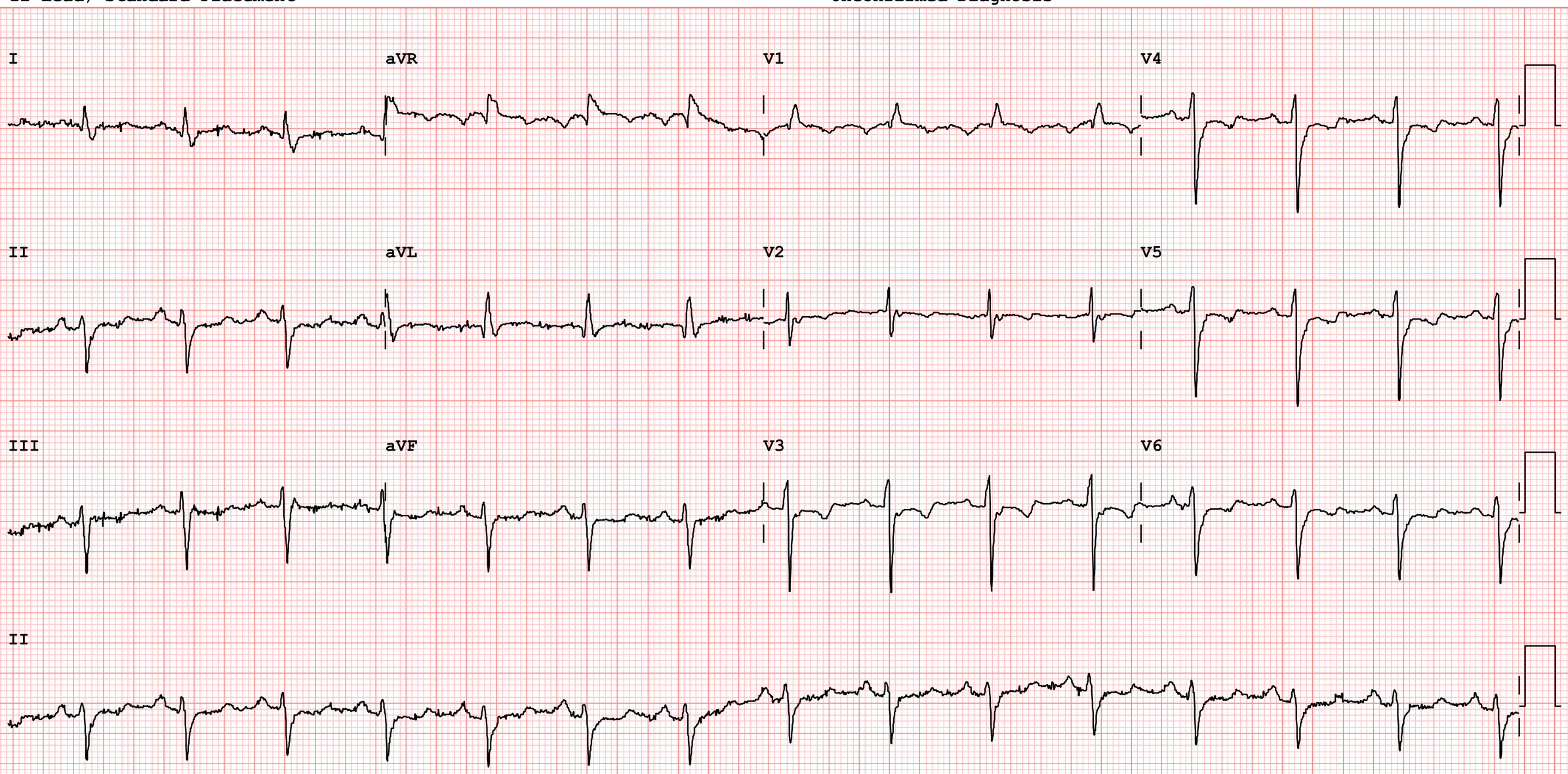
THUMMALAPELLY JANARDHAN 13/02/2024 11:18:04

68 Years Male SRINIVASA HEART CENTRE,HNK,WGL.

Rate	90	. SINUS RHYTHM.....normal P axis, V-rate 50- 99
RR	667	. LEFT ATRIAL ENLARGEMENT.....P, P'>60mS, <-0.15mV V1
PR	179	. RBBB AND LAFB.....QRSd >120mS, axis(-40,240)
QRSD	128	. NONSPECIFIC T ABNORMALITIES, LATERAL LEADS.....T <-0.10mV, I aVL V5 V6
QT	348	. BASELINE WANDER IN LEAD(S) II
QTcB	426	
QTcF	398	
--AXIS--		
P	58	
QRS	-76	
T	33	

- ABNORMAL ECG -

12 Lead; Standard Placement Unconfirmed Diagnosis



Device: Speed: 25 mm/sec Limb: 10 mm/mV Chest: 10.0 mm/mV F 60~ 0.15-150 Hz 100B CL P?